Treatment Outcome of Early-stage Laryngeal Carcinoma Treated with Radical Radiotherapy Using Different Techniques: A Retrospective Study

Tavseef Ahmad Tali¹, Fiza Amin², Javaid Ahmad Dar³, Shahid Rashid Sofi¹, Mushtaq Ahmad Sofi¹, Nazir Ahmad Khan¹, Nazir Ahmad Dar⁴

¹Radiation Oncology, Sher-I-Kashmir Institute of Medical Sciences Skims Soura Srinagar, India. ²Gynaecology and Obstetrics, Skims Medical College Srinagar, India. ³Department of Cardiology, Christian Medical College Vellore, India. ⁴Statistican Pber Sher-I-Kashmir Institute of Medical Sciences Skims Soura Srinaga, India.

Abstract

Aim: The aim was to evaluate the treatment outcomes and prognostic characteristics of patients with early-stage glottic laryngeal carcinoma who underwent radical radiotherapy (RT) with different techniques. **Materials and Methods:** Radiotherapy was applied using the 2D conventional technique, 3DCRT (three dimensional conformal radiotherapy and IMRT (intensity modulated radiation therapy). Clinical T stages were 12 (48%) for T1a, 5 (20%) for T1b and 8 (32%) for T2. Stage and anterior commissure involvement were analyzed as prognostic factors. **Results:** There were 12 (48%) patients with T1a, 5 (20%) patients with T1b and 8 (32%) patients with T2 cancer. 5 years of overall survival and diseases free survival for T1a, T1b, T2 were found to be 91%, 80%, 62% and 91%, 80%, 62% respectively. 5 year survival for patients without and with involvement of anterior commissure was 92% and 67% respectively. Hence, showing poor survival in patients with T2 lesion or T1 lesion with involvement of anterior commissure. **Conclusion:** In early-stage laryngeal carcinomas, radical RT is a function sparing and effective treatment modality with excellent survival rates, regardless of treatment techniques.

Keywords: Radical radiotherapy- Overall survival (OS)- Diseases free survival (DFS)

Asian Pac J Cancer Care, 8 (2), 269-273

Submission Date: 11/17/2022 Acceptance Date: 03/25/2023

Introduction

Early laryngeal cancer, especially of the glottis, is primarily a local disease, and radiotherapy is the main treatment used to preserve the larynx. Early glottic cancer (T1-T2) is a highly treatable disease with excellent survival rates. Available treatment options include CO_2 transoral laser microsurgery (CO₂ TOLMS), open partial laryngectomy (OPL), or radiotherapy (RT). To date, there is no clear evidence regarding the effectiveness of surgical treatment (CO₂ TOLMS and OPL) over RT, including a recent Cochrane analysis [1-6].

Radiation is the primary nonsurgical treatment for early stage glottic tumours (i.e., T1, T2/N0). Although radiotherapy techniques and doses may vary, a standard course of radiation for glottic cancer usually consists of a total of 60-70Gy administered in single daily fractions over 6-7 weeks. Advantages of radiotherapy include the avoidance of surgery and the subsequent hospitalization. A useful voice is preserved in 80-95% of patients who were treated with radiation for an early glottic tumor. Of these patients, 80-90% are reported to have good-to-excellent voice quality. Radiation failures can be salvaged successfully with surgery.

Five years of local control rates are 85–94% for T1 glottic cancers and 70–85% for T2 with radical RT in the literature [7-12]. Since a randomized trial from Japan demonstrated better local control rates with hypo-fractionated RT regimens, the use of such treatment modalities became more common [13]. However, the

Corresponding Author:

Dr. Tavseef Ahmad Tali

Senior Resident Radiation Oncology, SKIMS Soura Srinagar, India. Email: ahmad.tavseef90@gmail.com

increase in local control rates provided by different fractionation regimens and new RT techniques has no impact on overall survival rates.

The implementation of new radiotherapy techniques such as carotid-sparing treatments has led to a decrease in non-malignant deaths and is used more often in the treatment of early-stage laryngeal carcinoma patients [14]. In this study, we evaluated the treatment outcomes and the prognostic factors of patients with early-stage glottic laryngeal carcinoma.

Materials and Methods

Patients

In this study, 25 cases with T1-T2/N0 glottic laryngeal carcinoma, who underwent radical RT between January 2017 to December 2021 were evaluated retrospectively. The median age of patients was 60 years, and a clear majority of them were men (96%). The histopathological diagnosis was squamous cell carcinoma.

Diagnosis and Staging

Patients were assessed with detailed head and neck and systemic physical examination, whole blood count, and chest X-ray. The patients were staged with direct laryngoscopy and biopsy under anaesthesia. In patients with anterior commissure involvement, the cartilage involvement was evaluated by computed tomography (CT).

Radiotherapy

Radical RT was applied to patients with stage I glottic carcinoma and stage II disease (inoperable, low performance, comorbid disease, or patient preference). Patients were treated with two-dimensional (2D) conventional technique, 3DCRT (three-dimensional conformal radiotherapy and IMRT (intensity modulated radiation therapy) techniques.

Statistics

Overall survival was calculated from the first day of

diagnosis to the any cause of death. The locoregional failure event/time was used to calculate disease-free survival. Disease-free survival (DFS) is defined as the time from radiotherapy start, until disease recurrence or death. Stage and anterior commissure involvement were evaluated as prognostic factors. Survival analysis was done by using SPSS software with the Kaplan–Meier method.

Follow-Up

The treatment response and side effects were assessed at least once a week during RT. Response evaluation was done by flexible and/or direct laryngoscopy and CECT at 2–4 months after treatment. Follow-up was carried out every 2-3 months for the first 2 years after RT, every 6 months between 3 and 5 years.

Early and late side effects (according to RTOG/EORTC criteria) and the response assessment were carried out together with an ENT specialist and a radiation oncology specialist. Direct laryngoscopy and biopsy was performed in case of any pathologic findings. In any case of failure, each patient was evaluated individually and salvage treatments were planned accordingly.

Results

In our study we retrospectively analysed data of 25 patients who were treated for early glottis squamous cell carcinoma (T1N0M0/T2N0M0) with definitive radiation therapy using different techniques between January 2017 to December 2021. Out of 25 patients, 24 were males and 1 was a female. Mean age of the patients was 60 years. In 24 out of 25 patients, smoking was identified as a risk factor, and hoarseness of voice was identified as the most prevalent symptom.

12 (48%) patients had T1a cancer, 5 (20%) had T1b cancer, and 8 (32%) had T2 cancer. Out of the 25 patients, 12 (48%) had anterior commissure involvement (Table 1).

All of these patients received radical radiation over a period of 6 weeks and 3 days with five fractions each week at a dose of 66 Gy in 33 fractions @ 2 Gy per fraction.

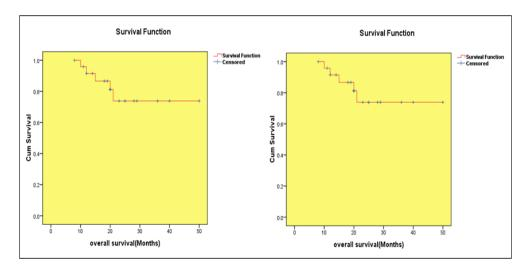

Figure 1. Overall Survival (OS) and Disease Free Survival (DFS).

Variables	Category	n=25	%
Gender	Male	24	96
	Female	1	4
Smoking	Smoker	24	96
	Non Smoker	1	4
Symptom	Hoarseness of voice	24	96
	Upper respiratory tract infection	1	4
HPE	Poorly Differentiated Squamous Cell Carcinoma	5	20
	Moderately Differentiated Squamous Cell Carcinoma	8	32
	Well Differentiated Squamous Cell Carcinoma	12	48
T Stage	Tla	12	48
	T1b	5	20
	Τ2	8	32
Anterior Commissure	Yes	12	48
Involved	No	13	52

Table 1. Baseline Characteristics of the Patients

Table 2. Overall and Disease Free Survival

Parameter	Categories	Overall Survival (OS)			Disease Free Survival (DFS)		
		Mean	Median	Sd	Mean	Median	Sd
HPE	P.D.Sq cell ca	18	20	7	16	18	7
	M.D Sq.cell.ca	22	22	10	20	19	10
	W.D.Sq cell ca	24	20	11	21	19	10
T-stage	T1a	28	27	9	27	26	9
	T1b	23	22	12	24	24	13
	T2	20	20	8	18	18	7
Anterior	Yes	19	20	8	17	18	7
Commissure							
Involved	No	24	21	11	22	19	11

These patients had a response assessment utilising CECT and direct laryngoscopy six weeks after the radiation treatment was finished. It was discovered that 21 patients (or 84%) had a full clinico-radiological response, while 4 patients had residual disease and required a partial laryngectomy as a result. Two of the four patients who had residual disorders after finishing radiation treatment had T2 lesions, while the other two had T1 lesions that had anterior commissure involvement.

Out of 25 patients 14 (56%) were treated with the conventional technique, 6 (24%) with 3DCRT and 4 (16%) with IMRT. The overall survival rate was the same regardless of the technique used. The most frequent acute toxicities observed in the majority of individuals were Grade 1 skin toxicity and odynophagia. None of them displayed late toxicity.

The mean and median overall and disease-free survival for patients with well-differentiated glottic squamous cell carcinoma in our study were [24, 20] and [21, 19] months, respectively. This survival was statistically significant (p<0.001) (Table 2).

5 year overall survival (OS) and diseases free survival (DFS) for whole group was 80% and 78% (Figure 1) and for T1a, T1b, T2 were found to be 91%, 80%, 62% and

88%, 75%, 59% respectively (Figure 2). 5 year survival for patients with and without involvement of anterior commissure was 67% and 92% respectively. Hence, showing poor survival in patients with involvement of anterior commissure (Figure 3).

Discussion

Early-stage glottic laryngeal carcinomas can be cured by radical RT or local surgical excision. The treatment decision depends on the patient's preference as well as the technical possibilities and experience of the treatment team or the disease-specific features such as tumor location, single or bilateral vocal cord, and anterior commissure involvement.

In our study, 5 years of overall survival was 80% for the whole group and 91%, 80%, 62% for T1a, T1b and T2. Diseases free survival was 78% for the whole group and 88%, 75%, 59% for T1a, T1b and T2 respectively. These results are similar to those reported in many studies. Thariat et al. evaluated 155 patients with T1 and T2 glottic carcinomas. Overall survival was 75% for the whole group, 85% for T1a, 72% for T1b, 59% for T2. Disease-free survival was 68% for the whole group,

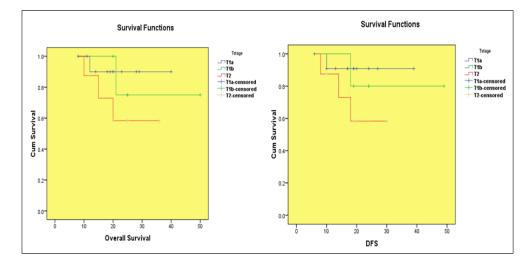

Figure 2. Overall Survival and Disease Free Survival with T Stage.

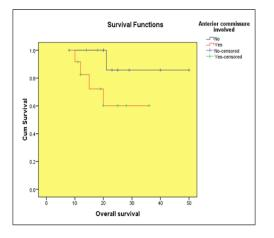

Figure 3. Overall Survival with and without Involvement of Anterior Commissure

77% for T1a, 51% for T1b, 58% for T2 respectively [15]. Johansen et al. from Denmark has evaluated 861 glottic laryngeal carcinoma cases retrospectively and reported 5 years of disease-specific survival rates for T1a, T1b, and T2 tumors to be 95%, 93%, and 83%, respectively [12]. Chera et al. evaluated retrospectively 585 patients with T1N0, T2N0 glottic larynx carcinoma treated by RT at Florida University. In this study, 5 years of local control rates were reported as 94% for T1a; 93% for T1b; 80% for T2a, and 70% for T2 [10].

In our study, stage and anterior commissure involvement are evaluated as prognostic factors in univariate analyses. Stage (p < 0.001) and anterior commissure involvement (p < 0.001) were found to be significant in overall survival and disease-free survival. Patients with T2NOMO and involvement of anterior commissure were having poor survival and these results were consistent with many other studies which determined that stage and anterior commissure involvement are the prognostic factors in early stage glottic carcinoma [16-21].

In our study, using conventional or conformal radiation techniques had no effect on overall survival and toxicity profile was also same proving none beneficial over the other. In conclusion, radical radiotherapy remains an efficient option in the treatment of early glottic carcinomas providing a high local control rate with excellent functional results in laryngectomy-free patients, regardless of treatment techniques. This strategy should be discussed according to the tumour stage, feasibility of conservative surgery and patient's preferences.

Conflict of interest Nil

Funding Nil

References

- Higgins KM, Shah MD, Ogaick MJ, Enepekides D. Treatment of early-stage glottic cancer: meta-analysis comparison of laser excision versus radiotherapy. Journal of Otolaryngology - Head & Neck Surgery = Le Journal D'oto-Rhino-Laryngologie Et De Chirurgie Cervico-Faciale. 2009 Dec;38(6):603-612.
- Feng Y, Wang B, Wen S. Laser surgery versus radiotherapy for T1-T2N0 glottic cancer: a metaanalysis. ORL; journal for oto-rhino-laryngology and its related specialties. 2011;73(6):336-342. https://doi. org/10.1159/000327097
- Sjögren EV. Transoral Laser Microsurgery in Early Glottic Lesions. Current Otorhinolaryngology Reports. 2017;5(1):56-68. https://doi.org/10.1007/ s40136-017-0148-2
- 4. Warner L, Chudasama J, Kelly CG, Loughran S, McKenzie K, Wight R, Dey P. Radiotherapy versus open surgery versus endolaryngeal surgery (with or without laser) for early laryngeal squamous cell cancer. The Cochrane Database of Systematic Reviews. 2014 Dec 12;2014(12):CD002027. https:// doi.org/10.1002/14651858.CD002027.pub2
- Hendriksma M, Heijnen BJ, Sjögren EV. Oncologic and functional outcomes of patients treated with transoral CO2 laser microsurgery or radiotherapy for T2 glottic carcinoma: a systematic review of the

literature. Current Opinion in Otolaryngology & Head and Neck Surgery. 2018 04;26(2):84-93. https://doi. org/10.1097/MOO.00000000000438

- 6. Warner L, Lee K, Homer JJ. Transoral laser microsurgery versus radiotherapy for T2 glottic squamous cell carcinoma: a systematic review of local control outcomes. Clinical otolaryngology: official journal of ENT-UK ; official journal of Netherlands Society for Oto-Rhino-Laryngology & Cervico-Facial Surgery. 2017 06;42(3):629-636. https://doi.org/10.1111/ coa.12790
- Aaltonen LM, Rautiainen N, Sellman J, Saarilahti K, Mäkitie A, Rihkanen H, Laranne J, et al. Voice quality after treatment of early vocal cord cancer: a randomized trial comparing laser surgery with radiation therapy. International Journal of Radiation Oncology, Biology, Physics. 2014 Oct 01;90(2):255-260. https://doi.org/10.1016/j.ijrobp.2014.06.032
- Yamazaki H, Suzuki G, Nakamura S, Yoshida K, Konishi K, Teshima T, Ogawa K. Radiotherapy for laryngeal cancer-technical aspects and alternate fractionation. Journal of Radiation Research. 2017 07 01;58(4):495-508. https://doi.org/10.1093/jrr/rrx023
- Mendenhall wm, Amdur rj, Morris cg, Hinerman rw. T1-T2N0 squamous cell carcinoma of the glottic larynx treated with radiation therapy. Journal of Clinical Oncology: Official Journal of the American Society of Clinical Oncology. 2001 Oct 15;19(20):4029-4036. https://doi.org/10.1200/JCO.2001.19.20.4029
- Chera BS, Amdur RJ, Morris CG, Kirwan JM, Mendenhall WM. T1N0 to T2N0 squamous cell carcinoma of the glottic larynx treated with definitive radiotherapy. International Journal of Radiation Oncology, Biology, Physics. 2010 Oct 01;78(2):461-466. https://doi.org/10.1016/j.ijrobp.2009.08.066
- 11. Cellai E, Frata P, Magrini SM, Paiar F, Barca R, Fondelli S, Polli C, et al. Radical radiotherapy for early glottic cancer: Results in a series of 1087 patients from two Italian radiation oncology centers. I. The case of T1N0 disease. International Journal of Radiation Oncology, Biology, Physics. 2005 Dec 01;63(5):1378-1386. https://doi.org/10.1016/j.ijrobp.2005.05.018
- 12. Johansen LV, Grau C, Overgaard J. Glottic carcinoma--patterns of failure and salvage treatment after curative radiotherapy in 861 consecutive patients. Radiotherapy and Oncology: Journal of the European Society for Therapeutic Radiology and Oncology. 2002 06;63(3):257-267. https://doi.org/10.1016/s0167-8140(02)00118-4
- 13. Yamazaki H, Nishiyama K, Tanaka E, Koizumi M, Chatani M. Radiotherapy for early glottic carcinoma (T1N0M0): results of prospective randomized study of radiation fraction size and overall treatment time. International Journal of Radiation Oncology, Biology, Physics. 2006 01 01;64(1):77-82. https://doi. org/10.1016/j.ijrobp.2005.06.014
- Samuels MA, Freedman LM, Elsayyad N. Intensitymodulated radiotherapy for early glottic cancer: transition to a new standard of care?. Future Oncology (London, England). 2016 Nov;12(22):2615-2630.

https://doi.org/10.2217/fon-2016-0156

- 15. Thariat J, Bruchon Y, Bonnetain F, Barillot I, Truc G, Peignaux K, Horiot J, Maingon P. Conservative treatment of early glottic carcinomas with exclusive radiotherapy. Cancer Radiotherapie: Journal De La Societe Francaise De Radiotherapie Oncologique. 2004 Oct;8(5):288-296. https://doi.org/10.1016/j. canrad.2004.08.003
- 16. Stokes WA, Abbott D, Phan A, Raben D, Lanning RM, Karam SD. Patterns of Care for Patients With Early-Stage Glottic Cancer Undergoing Definitive Radiation Therapy: A National Cancer Database Analysis. International Journal of Radiation Oncology, Biology, Physics. 2017 08 01;98(5):1014-1021. https:// doi.org/10.1016/j.ijrobp.2017.03.050
- 17. Sakata K, Aoki Y, Karasawa K, Hasezawa K, Muta N, Nakagawa K, Terahara A, Onogi Y, Sasaki Y, Akanuma A. Radiation therapy in early glottic carcinoma: uni- and multivariate analysis of prognostic factors affecting local control. International Journal of Radiation Oncology, Biology, Physics. 1994 Dec 01;30(5):1059-1064. https://doi.org/10.1016/0360-3016(94)90310-7
- Nur DA, Oguz C, Kemal ET, Ferhat E, Sülen S, Emel A, Münir K, Ann CSR, Mehmet S. Prognostic factors in early glottic carcinoma implications for treatment. Tumori. 2005;91(2):182-187. https://doi. org/10.1177/030089160509100215
- 19. Kitani Y, Kubota A, Furukawa M, Sato K. Prognostic factors for local control in patients receiving radiation therapy for early glottic cancer: anterior commissure involvement and effect of chemoradiotherapy. European archives of oto-rhino-laryngology: official journal of the European Federation of Oto-Rhino-Laryngological Societies (EUFOS): affiliated with the German Society for Oto-Rhino-Laryngology - Head and Neck Surgery. 2016 04;273(4):1011-1017. https:// doi.org/10.1007/s00405-015-3579-8
- 20. Fein DA, Lee WR, Hanlon AL, Ridge JA, Curran WJ, Coia LR. Do overall treatment time, field size, and treatment energy influence local control of T1-T2 squamous cell carcinomas of the glottic larynx?. International Journal of Radiation Oncology, Biology, Physics. 1996 03 01;34(4):823-831. https://doi.org/10.1016/0360-3016(95)02205-8
- 21. Dinshaw KA, Sharma V, Agarwal JP, Ghosh S, Havaldar R. Radiation therapy in T1-T2 glottic carcinoma: influence of various treatment parameters on local control/complications. International Journal of Radiation Oncology, Biology, Physics. 2000 Oct 01;48(3):723-735. https://doi.org/10.1016/s0360-3016(00)00635-0

\odot \odot \odot

This work is licensed under a Creative Commons Attribution-Non Commercial 4.0 International License.