REVIEW

Non-Syndromic Craniosynostosis in Children: Scoping Review

Hamidullaev D.I.¹, Yugay I.A.²

¹Karakalpakstan Medical Institute, Uzbekistan. ²Republican Specialized Scientific and Practical Medical Center of Neurosurgery Tashkent, Uzbekistan.

Abstract

Background: Craniosynostosis (CS) is a complex condition consisting of the early fusion of one or more cranial sutures in the intrauterine stage. The affected infant exhibits abnormal head shape at time of birth or shortly thereafter. It can be observed in normal individuals (non-syndromic CS or NSCS) or as a part of a multisystem syndrome. The purposes of the present ar-ticle were to carry out a scoping review on Non-Syndromic CS and to discuss the most important findings retrieved. Material and Methods: The steps of this scoping review were as follows: first, to pose a re-search question; second, to identify relevant studies to answer the research question; third, to select and retrieve the studies; fourth, to chart the critical data, and finally, to collate, summarize, and report the results from the most important articles. Relevant articles published over a 20-year period were identified and retrieved from five Internet databases: PubMed; EMBASE; Cochrane Library; Google Scholar, and EBSCO. Results: Fourteen articles were finally included in the present scoping review. The follo-wing four most important clinical issues are discussed: (I) normal cranial development, clinical manifestations, and pathogenesis of NCSC; (II) clinical evaluation of NCSC; (III) treatment and post-surgical follow-up; and (IV) additional considerations. Conclusions: NSCS may be present with associated head shapes. Multiple early surgical re-constructive options are currently available for the disorder. Pediatric Dentistry practitioners must be familiarized with this condition and form part of a multi-approach health team as those responsible for the opportune oral health care of the affected child.

Keywords: Craniosynostosis- cranial development- children- scoping review

Asian Pac Environ Cancer, 5 (Suppl 1), 61-65

Submission Date: 10/07/2022 Acceptance Date: 11/06/2022

Introduction

Children born with craniofacial anomalies exhibit multiple and complex problems when performing different physiologic functions, such as early feeding, hearing, and speech. Additionally, these conditions are strongly associated with dentofacial/occlusal abnormalities and can interfere in the psychosocial adjustment process [1]. Craniosynostosis (CS) refers to the premature fusion in the perinatal stage of one or multiple skull sutures, also denominated synostoses (sagittal, metopic, uni- and bi- lateral coronal, and lamboidal), which are commonly accom-panied by facial, trunk, and limb deformities [2-4]. This condition may occur either in an isolated way – representing about 85% of cases and called Non- Syndromic Craniosynostosis (NSCS) – or associated with more than 150 different structural malformations or syndromes (known as syndromic craniosynostoses) [5]. Some commonly cited CS syndromes include Apert, Crouzon, Pfeiffer, Muenke, Saethre-Chotzen, and Antley-Bixter [6-7].

CS was first described by the German Surgeon Samuel Thomas von Soemme-rring in 1791 [8]. In 1851, Virchow coined the term "craniosynostosis" and hypot-hesized that the phenomenon was the consequence of cretinism or meningeal in-flammation, while Moss (1959) thought that the cranial base was the source of the condition [9-10]. The incidence of CS has been estimated at 1 per 2,000-2,500 live newborns, thus comprising the second most common craniofacial disorder after orofacial clefts [4,11,12]. However, some of the malformations result in fetal death [13]. Approximately 80% of cases belong to

Corresponding Author: Dr. Hamidullaev D.I. Karakalpakstan Medical Institute, Uzbekistan. Email: nukusmed@mail.ru the NSCS group [7]. CS occurs more commonly overall in boys than in girls [4]. There is no predilection for a specific geographic region, ethnic group, or socioeconomic status [11]. Diagnosis of CS in infants is based on the observation of an abnormal head shape, together clinical and image (x-ray and three-dimensional [3D] Computed Tomography [CT] scan-ning) assessments, together with 3D soft and bone tissue reconstructions [12-14]. Treatment of this disorder is mainly surgical, consisting of the excision of fused sutures prior to 12 months of age.

In this context, it is important for Pediatric neurosurgion to be familiarized with the nuances of CS and to know its main clinical presentations. Thus, the main purposes of the present article were to carry out a scoping review of the most relevant litera-ture on CS and to discuss the most important findings collected during this process.

Materials and Methods

The present scoping review was carried out in accordance with guidelines for reporting the scoping review [15-17]. This framework includes five steps as follows: (I) designing the research question; (II) identifying relevant studies through a search of the literature; (III) study selection; (IV) data extraction and charting, and (V) collating, summarizing, and reporting the results.

Research question

A research question was structured based on the PICO format (Patient/Intervention/Comparison/Outcome) to scope the extent of research available on the clinical topic (NSCS) during the search process.

Results

We identified 107 references of potentially relevant articles. Follo-wing duplicate removal (n = 5), 102 articles were detail-screened, and 25 of them were selected for full-text review. Of these, 14 studies published between 1997 and 2020 were finally included in the present scoping review. The whole selection pro-cess is described in the flow diagram of Figure 1. Additionally, Table 1, 1 continue, 1-1 continue presents the general characteristics of the studies included in this scoping review. The majority of the articles were narrative reviews/guidelines; only three publications were original investigations, including one retrospective cohort study [8], one case-control study [5], and one descriptive/exploratory study [3]. Only one study [16] mentions in detail the main oral features/dental manifestations reported in pediatric patients with NSCS. After exploring the final selection of studies, a large amount of relevant clinical information was condensed. The main findings deriving from this process are enlisted in the Discussion section.

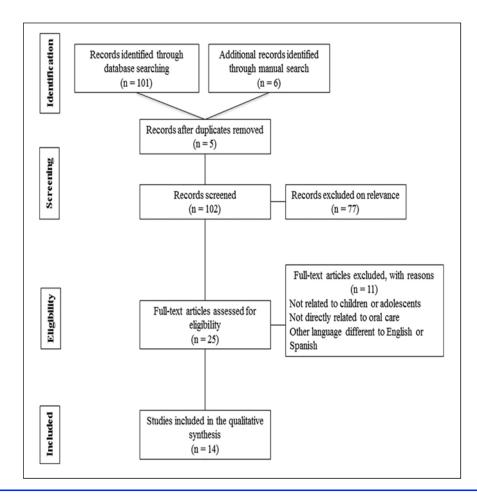

Figure 1. PRISMA Flow Diagram of Literature Search.

Authors, year -country	Study design: Topic	Main findings
Williams et al. 1999 -USA- [10]	Literature review: Brief description of the characteristic deformities produced by non- syndromic cranio-synostosis.	CS is defined as the premature conversion of the dynamic region of growth and resorption between two contiguous cranial bones into a static region of bony union or suture.
Ghali et al. 2002 -USA- [19]	Literature review: Functional considerations, diagnosis, classification, and principles of NSCS management.	In addition to useful general information on NSCS, this article provides some profusely illustrated and representative clinical cases of patients surgically treated and followed-up.
Kabbani et al. 2004 -USA- [18]	Literature review: Development, etiology of CS, diagnosis, classification, clinical and radiographic evaluation, complications, and management.	Some cases of deformational plagiocephaly (in which one side is more developed in the front and the other side is more developed in the rear) can be corrected with skull-molding helmets. Plain radiography is sufficient to diagnose single- suture CS.
Johnson & Wilkie, 2011 -UK- [14]	Literature review: Description of the approaches to clinical assessment of CS, and how genetic analysis can contribute to diagnosis and management.	The majority of genetically determined CS is characterized by autosomal dominant inheritance.
		Approximately one half of cases are accounted for by new mutations.
		It is important to recognize cases with a genetic cause; these are more likely associated with multiple suture synostosis and extra-cranial complications.
Garza & Khosla, 2012 -USA- [9]	Literature review: Non-syndromic craniosynostosis: common types, epidemiology, genetics, anatomic and neuro-developmental consequences, and management.	There are many surgical techniques and modifications for skull reconstruction.
		Selection of the technique depends on surgeon preference and experience.
		There are no clinical trials, to our knowledge, that compare esthetic and functional results.
Cloonan et al. 2013 -USA- [5]	A combination of two longitudinal case-control studies: Differences in psychosocial outcomes between children and parents with and without CS.	Preliminary evidence suggests that children with NSCS may present elevated risk of psychosocial problems, particularly those related with health quality of life (OR 95% CI = -0.72 to -0.44; p < 0.05).
	Study 1: Children with CS (n = 22) and children without CS (n = 18); ages = 4-5 years	
	Study 2: Children with NSCS ($n = 24$) and children unaffected controls ($n = 124$); aged 5-9 years.	
Nagaraja et al. 2013 -UK- [13]	Literature review: Embryology and development of the skull, classification, imaging, and description of different types of CS.	Relative frequencies of CS are sagittal 40-55%, coronal (unior bicoronal) 20-25%, metopic 5-15%, and lamboid (uni- or bilateral), 0-5%.
		Based on the CS head shape, descriptive terms include scaphocephaly, trigonocephaly, plagiocephaly, oxycephaly, brachycephaly, and turricephaly.

Discussion

After reviewing the main findings of the present scoping review, three relevant cli-nical topics regarding NSCS were considered of greatest interest in terms of the Pediatric Neurosurgery practice: (I) normal cranial development and pathogenesis of NCSC; (II) clinical evaluation of NCSC; (III) treatment of NSCS and postsurgi-cal follow-up, and (IV) additional considerations. The following discussion will be focused on the following four matters.

I. Normal cranial development, clinical manifestations, and pathogenesis of NCSC. During normal human body and head development, cranial growth achieves approximately 80% of the adult size at birth and its definitive size between 2.5 and 3 years of age. In the fetal or newborn skull, the flat bones are separated by four fontanelles and six major cranial sutures that participate in this process [4,18]. The paired frontal and parietal bones are separated at the midline by the metopic and sagittal sutures, respectively, the frontal and parietal bones are separated by the coronal sutures, and the parietal bones are separated from the single occipital bone by the lamboid sutures [14]. Each suture is composed by a dense fibrous connection that separates the individual cranial bones. Sutures allow for physiolo-gical skull expansion and also for transitory transvaginal (or birth canal) head com-pression, during birth [3,12]. Under normal circumstances, the sutures and fon-tanelles close at different times during life: from the age of 3 months of age until the third decade of life and even beyond [18]. However, and as a consequence of premature fusion of the calvarial suture, skull growth is restricted parallel to the af-fected suture; in addition, the growing brain beneath the suture is limited as well, due to the inability of the involved sutures to accommodate this structure [7]. In other words, distortion of the skull shape is primarily due to a combination of lack of growth perpendicular to the fused suture, and compensatory overgrowth at the non-fused sutures [14]. These conditions lead to compensatory brain expansion into regions of the cranial vault that are not affected by CS, causing a cranial pro-gressive deformity [4,12]. Thus, there are different types of NSCS-characteristic dysmorphic head shapes with specific clinical findings, depending on the number of sutures fused and the involved regions [3,12].

II. Single suture synostosis most frequently affects the sagittal suture, followed by the coronal, metopic, and lamboid sutures [14,18].

The pathogenesis of CS is unclear, complex,

Table 2. Surgical Interventions for the Differen	t Types of Craniosynostosis [4]	,9,10,18]. (VI.)
--	---------------------------------	------------------

Sagittal synostosis	The main objective is anteroposterior shortening to a near-total cranial vault reconstruction. The procedure involves either strip craniectomy or cranial vault remodeling with excision of the frontal, parietal, and occipital bones, which are trimmed and reshaped.
Coronal (unicoronal or bicoronal) synostosis	The objectives are to increase the anteroposterior dimensions of the calvaria, and frontoorbital advancement (forehead and superior and lateral periorbital skeleton).
Metopic synostosis	The main goal is to increase the volume of the anterior cranial fossa. It also requires frontoorbital reconstruction.
Lamboidal (unilateral or bilateral) synostosis	Principal surgical purpose is posterior vault reconstruction through occipital and parietal craniotomies or partial craniectomy for rearrangement.

and perhaps multifactorial, including intrinsic bone abnormalities, genetic mutations, and environmental (mechanical or biochemical) issues [9,12,13,14,19]. CS has been associated with metabolic condi-tions (hypophosphatemia, rickets), and with other risk factors as follows: fetal cons-traint (nulliparity, plurality, macrosomia); low birth weight; hyperthyroidism; ma-ternal smoking; pre-term delivery; exposure to teratogens; maternal consumption of valproate acid; shunted hydrocephalus, and excessive ingestion of antiacids [6,4]. A single genetic anomaly has not been identified as a causal factor for the condi-tion. The genes most frequently involved in CS include those encoding for the different fibroblast growth-factor receptors [14]; these mutations lead to defects in signaling and tissue interactions, resulting in abnormal suture maturation and cranial malformation, particularly in the syndromic type [2,7,8,14].

III. Clinical evaluation of NCSC. The most common clinical presentation of NSCS is an unusual head shape during the first year of life, in which the head may be long and narrow (scaphocephaly and/or dolichocephaly), or triangular at the front (trigonocephaly), or broad and flattened (brachycephaly), or skewed (plagiocepha- ly) [14]. Under these circumstances, the major functional complications associated with the disorder mentioned in the literature comprise intracranial hypertension, vi-sual impairment, limitation of brain growth, hydrocephalus, and neuropsychiatric disorders; these anomalies are often irreversible [6,8,19].

Clinical evaluation consists of palpation of the skull for any movement, ridging, and the presence of fontanelles; sometimes, specific quantitative cranial anthropometric measurements are performed [18,19]. It is recommend that the examination follow a set pattern to avoid overlooking clues, starting with the hands and feet, looking for congenital anomalies. NSCS should be differentiated from other craniofacial disorders, for instance, positional plagiocephaly [6,14].

IV. Treatment of NSCS and post-surgical follow-up. If left untreated, NSCS can result in aggravated craniofacial deformities, which may lead to psychosocial issues as the child interacts with peers during development, due to visible facial dif-ferences or language/visual/behavior impairments [4,6,9]. Affected children may have an increased risk for psychosocial and cognitive difficulties, and consequently, a diminished health-related quality of life [5]. In addition, parents are psychologically influenced by the experience of having a child with birth anomaly, for instance, parents exhibit behavioral patterns such as stress due to the surgical procedure, possible infant mortality, and concerns regarding the child's future. These factors likely affect the care-giving process and the child's psychosocial adaptation [5]. General management of infants and children with NSCS is directed toward correcting and preventing progression of the skull deformity, stabilizing the elevated intracranial pressure, maintaining the airway, and supporting the feeding, optimal oral health, and eye protection [14]. It is suggested that patients be mana-ged in a specialized pediatric craniofacial center with all of the necessary medi-cal/ dental staff, technical expertise, resources, and equipment [3]. The disorder is usually treated surgically soon after diagnosis to unlock and reshape the bones in order to optimize correction of the craniofacial malformations to reduce the effects of the increased intracranial pressure, and for functional and esthetic reasons [6]. For these purposes, minimally invasive techniques have been proposed to reduce surgical morbidity, with significantly less blood loss and shorter hospital stay [18]. Currently, there are diverse recommended surgical techniques that include the following: open calvarial reconstruction; strip craniectomy with the use of a post-operative molding helmet; strip craniectomy with spring implantation, endoscopic suture release, and cranial distraction osteogenesis [6,10]. Fundamental aspects of the surgical management of different craniosynostoses are described in Table 2. Timing of the surgical procedure has been advocated during the first few weeks after birth or during the first year of life, preferably prior to 9 months of age [18,19]. In some severely affected patients, a second surgical intervention is indica-ted to correct residual deformities [8]. Additionally, newly available biomaterials have been recently developed together with recent advances in pediatric anesthesia, for employment in the treatment of children with NSCS, for instance, bone substi-tutes such as resorbable fixation systems and hydroxyapatite cements [10,19].

In any case, after reparative surgery, patient control and follow-up continue throughout childhood and adolescence until skeletal maturity [3,9]. Affected children under 5 years of age are reviewed annually, whereas children over 5 years of age are seen every other year. These frequencies vary with the stability of the de-formity and its consequences. At these appointments, patients should be evaluated for signs and symptoms of increased intracranial pressure (e.g., headache, nausea and vomiting, developmental delay, irritability, visual disturbances, declining aca-demic performance, and seizures) and for esthetic results [12,19]. V. Additional considerations. The American Association of People with Disabili-ties (AAPD) states that "patients with craniofacial anomalies require dental care throughout life as a direct result of their condition and as an integral part of the treatment process". In this regard and according to De Coster et al., unlike the syn-dromic type, little has been reported on oral features and dental manifestations of patients with NSCS.

In conclusions, NSCS may continue to be a diagnostic and therapeutic challenge. Early recogni-tion, diagnosis, and proper management of the NSCS should be performed by a competent multidisciplinary medical/dental team, with the common aim of impro-ving the function and the psychological well-being of the patient. Pediatric Dentis-try practitioners must be active participants in these teams. In addition, they should always be aware that children affected by NSCS are at higher risk of exhibiting psychosocial sequelae that affect the process of providing adequate oral health care. However, early management of this condition can bring about significant im-provements in the patient's quality of life.

References

- Fernández V JP, Chica H G, Goycoolea R A. [Craniosynostosis, a pe-diatric perspective]. Revista Chilena De Pediatria. 2020 Dec;91(6):953-960. https://doi.org/10.32641/rchped. vi91i6.1470
- Proctor MR, Meara JG. A review of the management of singlesuture craniosynostosis, past, present, and future. Journal of Neurosurgery. Pediatrics. 2019 Dec 01;24(6):622-631. https://doi.org/10.3171/2019.7.PEDS18585
- Puente-Espel J, Rios-Lara y Lopez RL, Moreno-Álvarez MC, Morel-Fuentes EJJ. Craniosynostosis: A multidisciplinary approach based on medical, social and demographic factors in a developing coun-try. Revista Médica del Hospital General de México. 2016 Oct 01;79(4):230-239. https://doi. org/10.1016/j.hgmx.2016.04.002
- Tahiri Y, Bartlett SP, Gilardino MS. Evidence-Based Medicine: Nonsyn-dromic Craniosynostosis. Plastic and Reconstructive Surgery. 2017 07;140(1):177e-191e. https:// doi.org/10.1097/PRS.00000000003473
- Cloonan YK, Collett B, Speltz ML, Anderka M, Werler MM. Psychoso-cial outcomes in children with and without nonsyndromic cranio-synostosis: findings from two studies. The Cleft Palate-Craniofacial Journal: Official Publication of the American Cleft Palate-Craniofacial Association. 2013 07;50(4):406-413. https://doi.org/10.1597/11-074
- Governale LS. Craniosynostosis. Pediatric Neurology. 2015 Nov;53(5):394-401. https://doi.org/10.1016/j. pediatrneurol.2015.07.006
- Buchanan EP, Xue Y, Xue AS, Olshinka A, Lam S. Multidisciplinary care of craniosynostosis. Journal of Multidisciplinary Healthcare. 2017 07 06;10:263-270. https://doi.org/10.2147/JMDH.S100248
- Zakhary GM, Montes DM, Woerner JE, Notarianni C, Ghali GE. Surgi-cal correction of craniosynostosis. A review of 100 cases. Journal of Cranio-Maxillo-Facial Surgery: Official Publication of the European As-sociation for Cranio-Maxillo-Facial Surgery. 2014 Dec;42(8):1684-1691. https:// doi.org/10.1016/j.jcms.2014.05.014
- Garza RM, Khosla RK. Nonsyndromic craniosynostosis. Seminars in Plastic Surgery. 2012 05;26(2):53-63. https:// doi.org/10.1055/s-0032-1320063

- Williams JK, Ellenbogen RG, Gruss JS. State of the art in cranio-facial surgery: nonsyndromic craniosynostosis. The Cleft Palate-Craniofacial Journal: Official Publication of the American Cleft Palate-Craniofacial Association. 1999 Nov;36(6):471-485. https://doi.org/10.1597/1545-1569_1999_036_0471_sotaic_2.3.co_2
- Flaherty K, Singh N, Richtsmeier JT. Understanding craniosynostosis as a growth disorder. Wiley Interdisciplinary Reviews. De-velopmental Biology. 2016 07;5(4):429-459. https://doi.org/10.1002/wdev.227
- Morris LM. Nonsyndromic Craniosynostosis and Deformational Head Shape Disorders. Facial Plastic Surgery Clinics of North America. 2016 Nov;24(4):517-530. https:// doi.org/10.1016/j.fsc.2016.06.007
- Nagaraja S, Anslow P, Winter B. Craniosynostosis. Clinical Radi-ology. 2013 03;68(3):284-292. https://doi. org/10.1016/j.crad.2012.07.005
- Johnson D, Wilkie AOM. Craniosynostosis. European journal of human genetics: EJHG. 2011 04;19(4):369-376. https:// doi.org/10.1038/ejhg.2010.235
- Arksey H, O'Malley L. Scoping studies: towards a methodological framework. International Journal of Social Research Methodology. 2005 02 01;8(1):19-32. https://doi. org/10.1080/1364557032000119616
- 16. Bragge P, Clavisi O, Turner T, Tavender E, Collie A, Gruen RL. The Global Evidence Mapping Initiative: scoping research in broad topic areas. BMC medical research methodology. 2011 06 17;11:92. https://doi. org/10.1186/1471-2288-11-92
- Moher D, Liberati A, Tetzlaff J, Altman DG. Preferred reporting items for systematic reviews and meta-analyses: the PRISMA state-ment. International Journal of Surgery (London, England). 2010;8(5):336-341. https://doi. org/10.1016/j.ijsu.2010.02.007
- Kabbani H, Raghuveer TS. Craniosynostosis. American Family Physician. 2004 06 15;69(12):2863-2870.
- Ghali GE, Sinn DP, Tantipasawasin S. Management of nonsyn-dromic craniosynostosis. Atlas of the Oral and Maxillofacial Surgery Clinics of North America. 2002 03;10(1):1-41. https://doi.org/10.1016/s1061-3315(01)00003-8

This work is licensed under a Creative Commons Attribution-Non Commercial 4.0 International License.