DOI:10.31557/APJCC.2023.8.3.517

RESEARCH ARTICLE

Clinicopathological Evaluation of Gallbladder Lesions in Cholecystectomy Specimens with Special Emphasis on Incidentally Detected Cases of Gallbladder Carcinoma: An Immunohistochemical Study of Cytokeratin 7 and Cytokeratin 20

Kakoli Bora, Chandan Jyoti Saikia

Department of Pathology, Fakhruddin Ali Ahmed Medical College & Hospital, Barpeta, Assam, India.

Abstract

Background and objective: Cholecystectomy specimens exhibit a wide clinicopathological spectrum, ranging from common non-neoplastic diseases to rare neoplastic lesions. Histopathological examination remains the gold standard for definitive diagnosis. Gallbladder cancers (GBCs) are rare, accounting for 0.5% to 1.09% of all gallbladder lesions. These cancers are either clinically suspected or incidentally diagnosed following cholecystectomy. Materials and Methods: This hospital-based cross-sectional study included all cases diagnosed clinically and radiologically as cholecystitis and subsequently subjected to cholecystectomy. Histopathological diagnosis of gallbladder lesions, age and sex distribution across different gallbladder pathologies, association with gallstones, pathological pT staging of malignant cases, and CK7 and CK20 immunohistochemical findings in malignant cases were observed in this study. Results: A total of 340 gallbladder specimens were examined histopathologically, revealing 12 cases of gallbladder carcinoma. The most common histopathological diagnosis was chronic cholecystitis (79.4%), followed by chronic cholecystitis with cholesterolosis (7.6%) and adenocarcinoma (3.5%). The most common age group for gallbladder lesions was the fourth decade (26.2%). The age range was 9-85 years, with a mean age of 39.4 years. Overall, females (83%) were more commonly affected than males (17%), with a male: female ratio of 1:4.96. Gallstones were present in 89.1% of all cases, including 83.3% of malignant cases. Incidentally detected gallbladder carcinoma represented 1.17% of the cases, with adenocarcinoma NOS being the most common histopathological type. Pathological pT staging was limited to pT1 and pT2, indicating early-stage disease. CK7 positivity was observed in 91.6% of cases, while CK20 positivity was found in 16.7% of cases. Both CK7 and CK20 were positive in 16.7% of cases, while both were negative in one case (8.33%). Conclusion: While chronic cholecystitis remains the most common histopathological diagnosis in gallbladder specimens, the possibility of incidental malignancy should be ruled out by mandatory routine histopathological examination of all cholecystectomy specimens.

Keywords: Histopathology- Cholecystitis- Gallbladder carcinoma- Immunohistochemistry- CK7- CK20

Asian Pac J Cancer Care, 8 (3), 517-523

Submission Date: 06/17/2023 Acceptance Date: 07/25/2023

Introduction

Gallbladder is the organ where bile is stored and concentrated, which helps in digestion of fat [1]. Cholecystectomy is one of the most frequently performed abdominal operation and the gallstones are one of the major causes of morbidity and mortality all over

the world affecting 10% of adult population [2]. In India, gallstone disease is seven times more common in the north as compared to the south. Northern and Northeastern states of Uttar Pradesh, Bihar, West Bengal, Orissa, and Assam show the high prevalence of the gall bladder

Corresponding Author:

Dr. Chandan Jyoti Saikia

Department of Pathology, Fakhruddin Ali Ahmed Medical College & Hospital, Barpeta, Assam, India.

Email: chandansaikia8@gmail.com

disease. This significant difference was attributed to the environmental factors, diet and lifestyle [3,4].

Cholelithiasis is one of the major gastrointestinal disorders, which is formed due to metabolic problems of hepatobiliary system. It is a major cause of morbidity and mortality throughout the world [5]. The estimated prevalence of gall stone disease in India is 2-29% with 7 times more common in North India than in South India [5,6]. Cholelithiasis cause various changes is gallbladder mucosa ranging from acute cholecystitis, chronic cholecystitis, polyp, empyema, eosinophilic cholecystitis, metaplasia, hyperplasia, dysplasia to carcinoma [7].

Gall Bladder Cancers (GBCs) are rare and account for 0.5% to 1.09% of all gall bladder lesions. It is either clinically suspected or incidentally diagnosed following cholecystectomy for gall stone disease [8].

Cytokeratins are well-described intermediate filament proteins of both normal epithelia and epithelial tumors. Antibodies to several different subtypes of cytokeratin have been available, including cytokeratin 7 (CK7) and cytokeratin 20 (CK20). In normal tissues, CK7 is typically found in simple epithelia from the gastrointestinal tract (including the gallbladder, hepatic ducts and pancreatic ducts), female genital tract (the endometrium and fallopian tube), breast, urinary tract (bladder), and respiratory tract (lung). In contrast, CK20 is found in more complex epithelia from the gastrointestinal tract (such as the gastric and intestinal mucosa), genitourinary tract (urothelium), squamous epithelia from any site, and Merkel cells. Because these cytokeratins usually retain their tissue specificity in their neoplastic counterparts, coordinate expression of these 2 cytokeratins has recently been proposed to help identify the site of origin of various metastatic carcinomas [9].

Studies on various carcinomas suggest that the combined use of Cytokeratin 7 and Cytokeratin 20 may provide helpful information for the discrimination of the origin of metastatic tumours of unknown primary location [10-12]. Again, comparison of the expression pattern of Cytokeratin 7 and Cytokeratin 20 in cases of chronic cholecystitis with lithiasis and in gall bladder carcinoma may highlight possible alterations linking inflammatory and metaplastic changes and carcinoma [13-16].

Aims and Objectives

The aims & objectives of the present study were -

- a) To study the histopathological features of different gall bladder lesion with special reference to malignancy.
- b) To investigate the co-ordinated expression of Cytokeratin 7 and Cytokeratin 20 in histologically confirmed gall bladder carcinoma.

Materials and Methods

It was a Hospital based cross-sectional Study and included 340 cholecystectomy cases received at the Department of Pathology; Fakhruddin Ali Ahmed Medical College and Hospital during the period of 1 year. Histopathological examination of the gallbladder specimens was done following standard protocols.

The specimens those fulfilled the inclusion criteria were included in the study and rest were excluded.

Inclusion criteria

• Formalin fixed cholecystectomy specimens excised for clinically or radiologically diagnosed gall bladder diseases with or without gall stones, polyp or porcelain gallbladder and received in Pathology Department.

Exclusion criteria

• Specimens received in a poorly preserved or autolysed state and improperly labelled were excluded from the study.

The study was conducted after getting permitted by the Institutional Ethical Committee under the IEC no. 10552. All the relevant clinical findings were noted and properly formalin fixed specimens were grossed with three sections each from fundus, body and neck region of the gall bladder. Extra sections were also taken from the tumour or any thickened area of wall in clinically suspicious cases of gallbladder cancer.

Sections were processed and were further subjected to Haematoxylin and Eosin (H&E) stain. H&E stain was done using Harris haematoxyline with a regressive staining method. Sections were examined microscopically and histomorphological evaluation for a wide spectrum of gall bladder lesions was done. The neoplastic lesions were further classified according to the latest

2019 WHO Classification of Digestive System Tumours that includes BilIN, ICPN and Carcinoma [17]. Immunohistochemical examination of malignant cases was done using CK7 & CK20 IHC markers following standard protocols.

Results

Detailed analysis of 340 cholecystectomy specimens was performed under parameters including age, sex, presence of gall stones, histopathological diagnosis, basic pathology of cases, classification of malignant cases with Pathological pT staging, presence of Perineural invasion (PNI) and Lymphovascular invasion (LVI) and CK7 & CK20 immunohistochemical staining status of malignant cases.

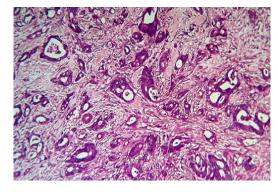

Figure 1. Microphotograph of Moderately Differentiated Adenocarcinoma of Gallbladder Showing Malignant Glands Infiltrating the Perimuscular Connective Tissue (40X)

Table 1. Showing Distribution of Cholecystectomy Specimens According to Histopathological Diagnosis

Serial No	Histopathological diagnosis	No of cases	Percentage %
1	Acute Cholecystitis	4	1.2
2	Acute on Chronic Cholecystitis	2	0.6
3	Chronic cholecystitis	270	79.4
4	Eosinophilic Cholecystitis	1	0.3
5	Xanthogranulomatous Cholecystitis	5	1.5
6	Chronic Cholecystitis with foreign body giant cell reaction	3	0.9
7	Chronic Cholecystitis with epithelial hyperplasia	4	1.2
8	Chronic Cholecystitis with adenomatous hyperplasia	4	1.2
9	Chronic Cholecystitis with antral metaplasia	2	0.6
10	Chronic Cholecystitis with epithelial dysplasia	7	2
11	Chronic Cholecystitis with cholesterosis	26	7.6
12	Adenocarcinoma	12	3.5
	Total	340	100

Table 2. Showing WHO Classification of the Malignant Gallbladder Cases

WHO Type	ICD-O code	No of cases
Adenocarcinoma NOS	8140/3	8
Intracystic papillary neoplasm with associated invasive carcinoma	8503/3	3
Mucinous adenocarcinoma	8480/3	1
Total		12

A. Histopathological Distribution of the Cases

There were 12 different types of histopathological diagnosis and the most common histopathological diagnosis was chronic cholecystitis (79.4%) followed by chronic cholecystitis with cholesterolosis (7.6%) and adenocarcinoma (3.5%). Incidentally detected gallbladder carcinoma (IGBC) is 1.17%. Details were shown in the Table 1.

Among the 340 cases, 311 cases (91.4%) were inflammatory lesion, 08 cases (2.3%) cases were hyperplasia, 02 cases (0.6%) were metaplasia, 07 cases (2%) cases were dysplasia and 12 cases (3.5%) were carcinoma.

B. Age Distribution

Age distribution in the present study was from 09

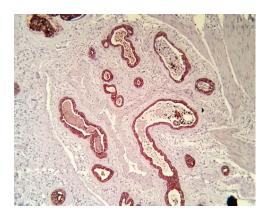

Figure 2. Microphotograph of Adenocarcinoma of Gallbladder Showing IHC Marker - CK7 positivity (10X)

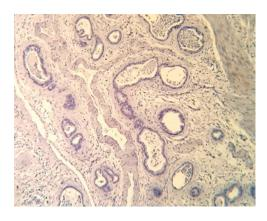

Figure 3. Microphotograph of Above Adenocarcinoma of Gallbladder Showing IHC Marker – CK20 Negative (10X)

years to 85 years with a mean age of 39.4 years. Again; age distribution in benign lesions of gallbladder cases was from 09 years to 85 years with a mean age of 38.9 years. Overall, the most common age group was 4th decade (26.2%) followed by 3rd decade (24.4%) and 5th decade (23.5%).

C. Sex Distribution

Overall females (83%) were more commonly affected than males (17%) and male: female ratio was 1:4.96. In cholesterosis cases; females (73%) were more commonly affected than male (27%). Again; in both benign and malignant lesions of gallbladder cases; females (83%) were more commonly affected than male (17%). All incidentally detected gallbladder carcinoma (IGBC) cases were observed in females (100%).

Table 3. Showing Pathological pT Staging of the Malignant Gallbladder Cases

Pathological staging	No of malignant cases	
pT1	6	
· pT1a	· 01	
· pT1b	· 05	
pT2	5	
· pT2a	· 04	
· pT2b	· 01	
pT3	1	
pT4	0	
Total	12	

D. Association of gallstones in the cholecystectomy cases

Out of total 340 gallbladder specimens; gallstones were found in 303 cases i.e. 89%. Again; out of 303 cases; number of male cases were 52 and females were 251 i.e. 82.8%. Out of 12 malignant cases; gallstones were associated with 10 cases i.e. 83%. Gallstones were present in all 07 gallbladder associated with dysplasia (100%).

E. WHO classification of the malignant cases

There were total 12 number of malignant cases and they were categorized in Table 2.

F. Differentiation of adenocarcinoma NOS cases

There were total 08 number of adenocarcinoma NOS cases and they were classified against their differentiation as:- 06 cases as well differentiated adenocarcinoma and 02 cases as moderately differentiated.

G. Pathological pT staging of the malignant cases

According to their pathological pT staging; the malignant cases were categorized in Table 3.

H. Perineural invasion (PNI) & Lymphovascular invasion (LVI) status in malignant case

Out of total 12 malignant cases; PNI was observed in 02 cases and both are diagnosed as moderately differentiated adenocarcinoma and pathological pT staging of the cases were pT2a & pT2b. LVI was not seen in any malignant cases.

I. Incidentally detected gallbladder carcinoma cases (IGBC)

In this study; 04 cases were detected incidentally with incidence rate of 1.17% (04/340) and all cases were female. Age distribution was 25 years to 60 years with a mean age of 46.25 years. The gallbladder wall thickness was ≥ 8 mm in all four cases; which may be one gross finding for gallbladder cancer. Out of total 04 cases; three cases were diagnosed as adenocarcinoma NOS and one case was diagnosed as Intracystic papillary neoplasm with associated invasive carcinoma. Regarding differentiation; 02 cases were diagnosed as well differentiated adenocarcinoma and 01 case as moderately differentiated adenocarcinoma (Figure 1). Pathological pT

staging of IGBC cases: 02 cases – pT1 and 02 cases – pT2. Details were shown in Table 4.

J. Immunohistochemistry for CK7 & CK20 findings

Out of 12 GBC cases; CK7 was positive in 91.6% (11/12) cases and CK20 was positive in 16.7% (2/12) cases. CK20 positive cases were diagnosed as adenocarcinoma NOS with pathological pT staging of pT1. Total number of CK7 & CK20 positive cases were 02, CK7 positive (Figure 2) & CK20 negative (Figure 3) cases were 09 and both negative cases was 01. Both CK7 & CK20 negative case was diagnosed as mucinous adenocarcinoma (Figure 4 and 5) with pathological staging pT2. Details were shown in Table 5.

Discussion

In the present study; the most common histopathological diagnosis was chronic cholecystitis (79.4%) which is correlated with other studies like Devi B et al [18] (82%), Mondal B et al [19] (79.8%).

The mean age group of the cholecystectomy cases was 39.4 years which is comparable to Gupta K et al [20] (41.69 years). 4th decade was the commonest age group in the present study; which is similar in the studies by Gupta K et al [20] and Islam Mj et al [21]. The age ranged from 25 years to 65 years in malignant gallbladder cases; which is comparable to Shah B et al [22], Bhattacharjee

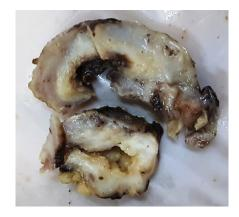

Figure 4. Showing Specimen of Gallbladder Having Thickened Gallbladder Wall (case of mucinous adenocarcinoma of gallbladder.

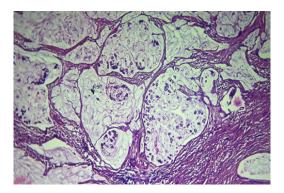

Figure 5. Microphotograph of Mucinous Adenocarcinoma of Gallbladder Showing Pools of Extracellular Mucin (40X)

Well differentiated adenocarcinoma

60

Serial No GB wall thickness in millimeter Age Yrs Histopathological type Pathological pT staging F 45 08 mm Well differentiated adenocarcinoma pT1b 2 55 F 08 mm Intracystic papillary neoplasm with pT1a associated invasive carcinoma 3 F 25 15 mm Moderately differentiated pT2b adenocarcinoma

Table 4. Showing the Detailed Parameters of the Incidentally Detected Gallbladder Carcinoma Cases

08 mm

Table 5. Showing the Co-ordinate Expression Status of CK7 and CK20 in Gall Bladder Carcinoma Cases

F

IHC markers	No of positive cases	Percentage (%)	
CK7+/CK20+	02/12	16.70	
CK7+/CK20-	09/12	75	
CK7-/CK20+	00/12	0	
CK7-/CK20-	01/12	8.33	

K P et al [23]. In the present study; the upper limit of age is lower than most of the other studies like Dutta U et al [24], Harikleia K et al [25], Hussain N H et al [26], Geramizadeh B et al [27]etc. The mean age in malignant cases was 49.8 years; which is comparable to other studies like Dutta U et al [24], Hussain N H et al [26], Shah B et al [22], Bhattacharjee K P et al [23].

In the present study; the male:female ratio among the cholecystectomy cases was 1:4.96; which is comparable to the studies - Mondal B et al [19] where male:female ratio was 1:4.2, Kumbhakar D et al [28] (1:4.71), Tiwari A et al [29] (1:4) and Gupta K et al [20] (1:3.9). All incidentally detected gallbladder carcinoma cases were found in females. Gall bladder disease is more common in females attributable to female sex hormones and sedentary lifestyle as the risk factors.

Gall stones cause obstruction that leads to development of chronic cholecystitis which, in turn, chronically predisposes to carcinoma of the gallbladder. Around 83.3% cases of gallbladder carcinoma are associated with gall stones in the present study; which is comparable to Kumar H et al [30] (80%) and Tiwari A et al [29] (80%). The incidence of incidentally detected gallbladder carcinoma was 1.17% which is comparable to the studies like Tiwari A et al [29] (1.25%), Yadav R et al [31] (1.26%). This observation is higher than the other studies like Jetley S et al [32] (0.96%) & Kumbhakar D et al [28] (0.75%).

In the present study, the most common type of carcinoma was adenocarcinoma NOS (66.7%) followed by Intracystic papillary neoplasm with associated invasive carcinoma and this observation is comparable to Giang T H et al [33] (60%), Hussain N H et al [26] (57.6%), Shah B et al [22] (71.4%) and Manuela S et al [34] (65.6%). There were 06 cases of well differentiated adenocarcinoma (75%) followed by 02 cases of moderately differentiated adenocarcinoma and 00 cases of poorly differentiated adenocarcinoma. This observation is comparable to other studies like Dutta U et al [24] (71.4% - Well differentiated adenocarcinoma) and Manuela S et al [34] (52.3% - Well differentiated adenocarcinoma). Perineural

invasion (PNI) is noted in 02 cases and no case had shown Lymphovascular invasion (LVI). Both are taken as prognostic parameter for gallbladder carcinoma.

pT2a

For pathological staging, there were 06 cases in stage pT1 (50%) followed by 05 cases in stage pT2 and one case in stage pT3. This observation is comparable to Siddiqui et al [35] (50% - pT1), Geramizadeh B et al [27] (55.5% - pT1) and Servet K et al [36] (61% - pT1).

Regarding immunohistochemistry findings, out of total 12 cases; 11 cases (91.6%) had shown CK7 positivity; which is higher than other studies like Duval J V. et al [9] (82%), Harikleia K et al [25] (69.05%) and Dursun N et al [37] (57%). Again; 02 cases had shown CK20 positivity (02/12, 16.7%) which is lower than other studies like Duval J V. et al [9] (27%), Harikleia K et al [25] (28.57%) and Dursun N et al [37] (27%).

In conclusion, although the most common gall bladder histopathology diagnosis is chronic cholecystitis, the possibility of any incidental malignancy needs to be ruled out by mandatory routine histopathological examination of all cholecystectomy specimens. Secondly; most of the gallbladder carcinoma cases express CK7 by immunohistochemical examination.

Acknowledgements

This research did not receive any specific grant from funding agencies in the public, commercial, or not-for-profit sectors.

Conflict of Interest

The authors declare no conflict of interest.

References

- Mehariya MK, Patel MB, Dhotre SV. Histopathological Study of gall bladder. Int J Res Med. 2014;3(4):96-9.
- Damor DNT, Chauhan DHM, Jadav DHR. Histological study of human gallbladder. International Journal of Biomedical and Advance Research. 2013 Oct 01;4(9):597. https://doi. org/10.7439/ijbar.v4i9.461
- Mohan H, Punia RPS, Dhawan SB, Ahal S, Sekhon MS.
 Original Article Morphological spectrum of gallstone
 disease in 1100 cholecystectomies in North India. 2005
 Dec 31.
- Srivastav AC, Srivastava M, Paswan R. Spectrum of clinicopathological presentations of gall bladder diseases in eastern UP. International Journal of Contemporary Medicine Surgery and Radiology. 2019;4(1):A18-A23.
- Strasberg SM. Clinical practice. Acute calculous cholecystitis. The New England Journal of Medicine.

- 2008 06 26;358(26):2804-2811. https://doi.org/10.1056/ NEJMcp0800929
- Elwood DR. Cholecystitis. The Surgical Clinics of North America. 2008 Dec;88(6):1241-1252, viii. https://doi. org/10.1016/j.suc.2008.07.008
- Singh P, et al. Histopathological spectrum of gall bladder lesions and association with cholelithiasis. International Journal of Medical and Health Research. 2018;4(9):134-8.
- 8. Kumari NS, Sireesha A, Srujana S, Kumar OS. Cholecystectomies A 1.5 year histopathological study. IAIM. 2016;3(9):134-39.
- Duval JV, Savas L, Banner BF. Expression of cytokeratins 7 and 20 in carcinomas of the extrahepatic biliary tract, pancreas, and gallbladder. Archives of Pathology & Laboratory Medicine. 2000 08;124(8):1196-1200. https:// doi.org/10.5858/2000-124-1196-EOCAIC
- Owen DA, Kelly JK. Pathology of the gallbladder, biliary tract, and pancreas. In LiVolsi VA, ed. Major Problems in Pathology. Philadelphia: WB Saunders. 2001;39:221-32.
- 11. Adsay NV, Bagci P, Tajiri T, Oliva I, Ohike N, Balci S, Gonzalez RS, et al. Pathologic staging of pancreatic, ampullary, biliary, and gallbladder cancers: pitfalls and practical limitations of the current AJCC/UICC TNM staging system and opportunities for improvement. Seminars in Diagnostic Pathology. 2012 08;29(3):127-141. https://doi.org/10.1053/j.semdp.2012.08.010
- 12. Halpert B. Morphological studies on the gallbladder. II. The "true Luschka ducts" and the "Rokitansky-Aschoff sinuses" of the human gallbladder. Bull Johns Hopkins Hosp. 1927;41:77-103.
- Chu P, Wu E, Weiss LM. Cytokeratin 7 and cytokeratin 20 expression in epithelial neoplasms: a survey of 435 cases. Modern Pathology: An Official Journal of the United States and Canadian Academy of Pathology, Inc. 2000 09;13(9):962-972. https://doi.org/10.1038/ modpathol.3880175
- McCluggage WG, Young RH. Immunohistochemistry as a diagnostic aid in the evaluation of ovarian tumors. Seminars in Diagnostic Pathology. 2005 02;22(1):3-32. https://doi. org/10.1053/j.semdp.2005.11.002
- Saad RS, Silverman JF, Khalifa MA, Rowsell C. CDX2, cytokeratins 7 and 20 immunoreactivity in rectal adenocarcinoma. Applied immunohistochemistry & molecular morphology: AIMM. 2009 05;17(3):196-201. https://doi.org/10.1097/PAI.0b013e31819268f2
- Al-Zahrani IH. The value of immunohistochemical expression of TTF-1, CK7 and CK20 in the diagnosis of primary and secondary lung carcinomas. Saudi Medical Journal. 2008 07;29(7):957-961.
- 17. Rao JC, Adsay NV, Arola J, Tsui WM, Zen Y. Carcinoma of gall bladder. In: Cree IA, editor. WHO classifiation of Tumours of the digestive system 5th ed. Lyon: IARC. 2019:283-88.
- 18. Devi B, et al. Histopathological Spectrum of Diseases in Gallbladder. National Journal of Laboratory Medicine. 2017;6(4):PO06-PO09.
- Mondal B, Maulik D, Biswas BK, Sarkar GN, Ghosh D. Histopathological spectrum of gallstone disease from cholecystectomy specimen in rural areas of West Bengal, India- an approach of association between gallstone disease and gallbladder carcinoma. International Journal Of Community Medicine And Public Health. 2016 Dec 22;3(11):3229-3235. https://doi.org/10.18203/2394-6040. ijcmph20163941
- 20. Gupta K, Faiz A, Thakral R, Mohan A, Sharma V. The spectrum of histopathological lesions in Gallbladder in

- cholecystectomy specimens. International Journal of Clinical and Diagnostic Pathology. 2019 01 01;2:146-151. https://doi.org/10.33545/pathol.2019.v2.i1c.22
- 21. Islam M, Akter S, Talukder A, Haque M. Role of Routine Histopathology of Gallbladder Specimen from Gallstone Disease to Detect Unsuspected Carcinoma. Journal of Bangladesh College of Physicians and Surgeons. 2019 09 30;37:186-190. https://doi.org/10.3329/jbcps.v37i4.43348
- Shah B, Degloorkar S. A retrospective audit of gall bladder histopathology following cholecystectomy. IP Journal of Diagnostic Pathology and Oncology. 2020 Dec 15;3(2):123-126.
- 23. Bhattacharjee PK, Nanda D. Prospective observational study on cholelithiasis in patients with carcinoma gall bladder in a tertiary referral hospital of Eastern India. Journal of Cancer Research and Therapeutics. 2019;15(1):153-156. https://doi. org/10.4103/jcrt.JCRT 939 17
- 24. Dutta U, Saikia P, Gogoi G, Borgohain M. Clinicopathological evaluation of gallbladder carcinoma with special emphasis on incidentally detected cases- A hospital based study. Indian Journal of Pathology and Oncology. 2019 06 28;6:309-314. https://doi.org/10.18231/j.ijpo.2019.057
- 25. Kalekou H, Miliaras D. Cytokeratin 7 and 20 expression in gallbladder carcinoma. Polish Journal of Pathology: Official Journal of the Polish Society of Pathologists. 2011;62(1):25-30.
- 26. Hamdani NH, Qadri SK, Aggarwalla R, Bhartia VK, Chaudhuri S, Debakshi S, Baig SJ, Pal NK. Clinicopathological study of gall bladder carcinoma with special reference to gallstones: our 8-year experience from eastern India. Asian Pacific journal of cancer prevention: APJCP. 2012;13(11):5613-5617. https://doi.org/10.7314/apjcp.2012.13.11.5613
- 27. Geramizadeh B, Kashkooe A. Incidental Gall Bladder Adenocarcinoma in Cholecystectomy Specimens; A Single Center Experience and Review of the Literature. Middle East Journal of Digestive Diseases. 2018 Oct; 10(4):249-253. https://doi.org/10.15171/mejdd.2018.118
- 28. Kumbhakar D. A Histopathological Study of Cholecystectomy Specimens. Journal of Medical Science And clinical Research. 2016 07 01;. https://doi.org/10.18535/jmscr/ v4i7.10
- Tiwari A, Rai R, Jain SK. Importance of Routine Histopathological Examination of Gallbladder Specimen in Detecting Incidental Malignancies. J Lumbini Med Coll. 2016;4(1):15-9.
- Kumar H, Kini H, Tiwari A. Histological evaluation of 400 cholecystectomy specimens. Journal of Pathology of Nepal . 2015;5:834-40.
- 31. Yadav R, Sagar M, Kumar S, Maurya SK. Incidental Gallbladder Carcinoma in North Indian Population: Importance of Routine Histopathological Examination of All Benign Gallbladder Specimens. Cureus. 2021 07;13(7):e16156. https://doi.org/10.7759/cureus.16156
- 32. Sujata J, S R, Sabina K, Mj H, Jairajpuri ZS. Incidental gall bladder carcinoma in laparoscopic cholecystectomy: a report of 6 cases and a review of the literature. Journal of clinical and diagnostic research: JCDR. 2013 01;7(1):85-88. https:// doi.org/10.7860/JCDR/2012/5001.2677
- 33. Giang TH, Ngoc TT, Hassell LA. Carcinoma involving the gallbladder: a retrospective review of 23 cases pitfalls in diagnosis of gallbladder carcinoma. Diagnostic Pathology. 2012 01 27;7:10. https://doi.org/10.1186/1746-1596-7-10
- 34. Stancu M, Căruntu ID, Giuşcă S, Dobrescu G. Hyperplasia, metaplasia, dysplasia and neoplasia lesions in chronic cholecystitis a morphologic study. Romanian Journal of Morphology and Embryology = Revue Roumaine De

- Morphologie Et Embryologie. 2007;48(4):335-342.
- 35. Siddiqui FG, Memon AA, Abro AH, Sasoli NA, Ahmad L. Routine histopathology of gallbladder after elective cholecystectomy for gallstones: waste of resources or a justified act?. BMC surgery. 2013 07 08;13:26. https://doi.org/10.1186/1471-2482-13-26
- 36. Kocaöz S, Turan G. Preneoplastic and neoplastic gallbladder lesions detected after cholecystectomy. Przeglad Gastroenterologiczny. 2019;14(3):193-197. https://doi.org/10.5114/pg.2019.82675
- 37. Dursun N, Escalona OT, Roa JC, Basturk O, Bagci P, Cakir A, Cheng J, Sarmiento J, Losada H, Kong SY, Ducato L, Goodman M, Adsay NV. Mucinous carcinomas of the gallbladder: clinicopathologic analysis of 15 cases identified in 606 carcinomas. Archives of Pathology & Laboratory Medicine. 2012 Nov;136(11):1347-1358. https://doi.org/10.5858/arpa.2011-0447-OA



This work is licensed under a Creative Commons Attribution-Non Commercial 4.0 International License.